# LYMPHATIC SYSTEM



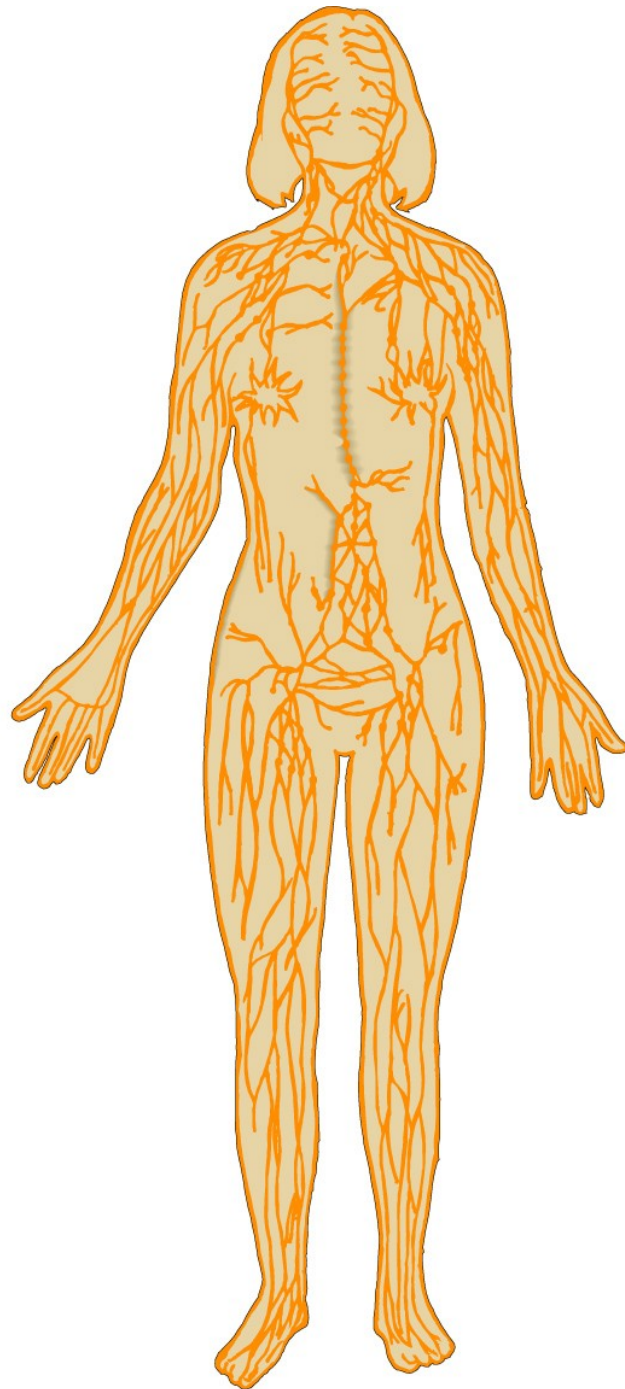

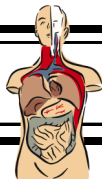

# LYMPHATIC SYSTEM





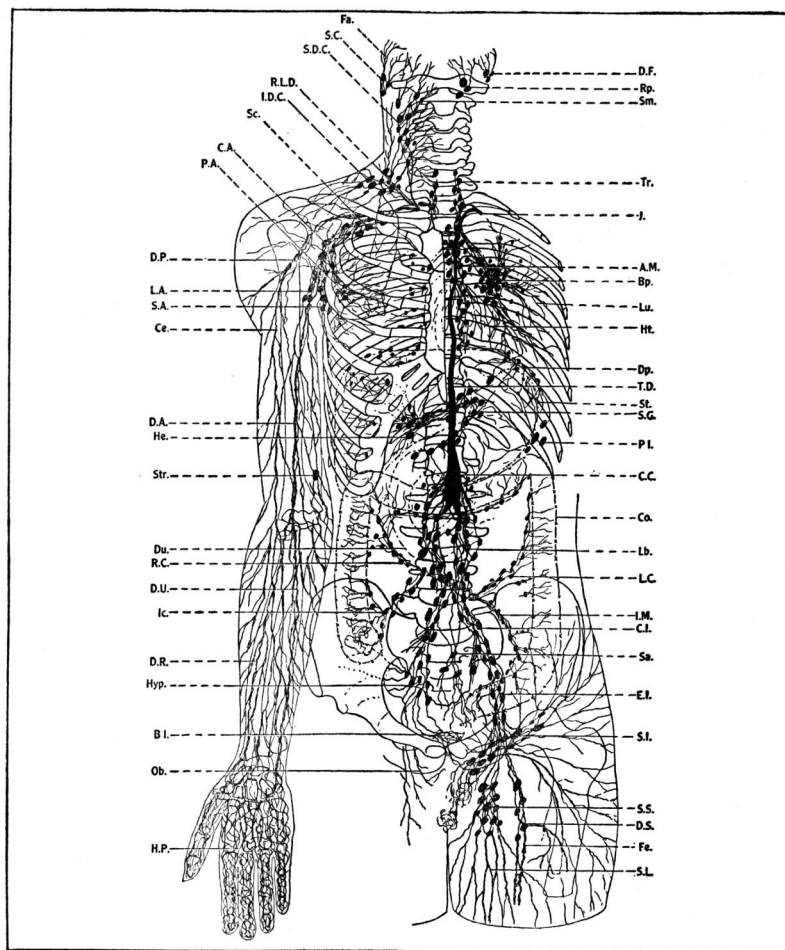

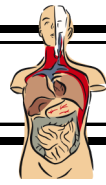

# LYMPHATIC SYSTEM



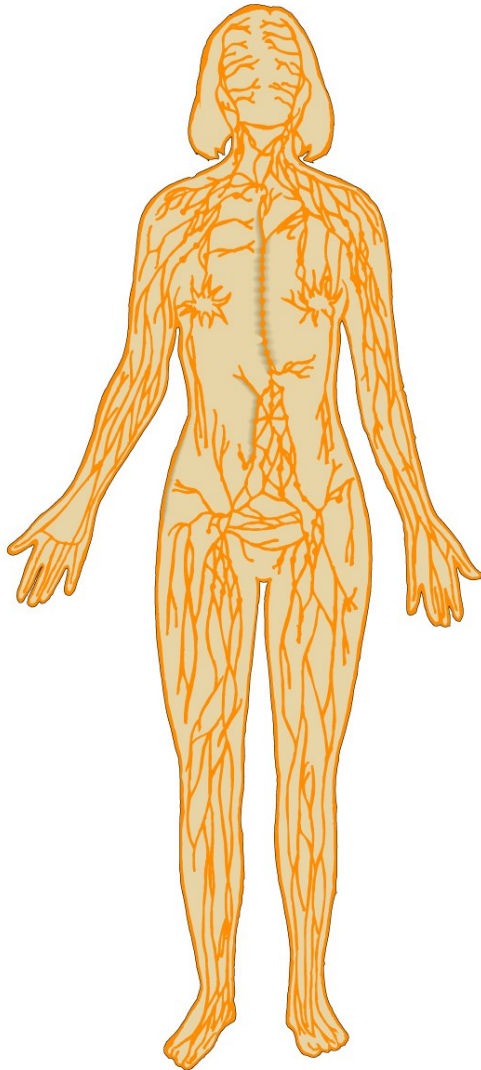

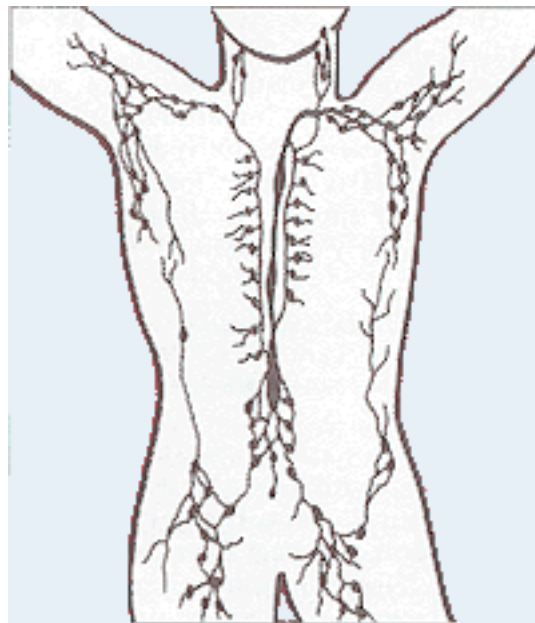

by:

---





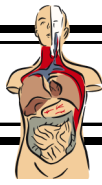

# ANATOMY



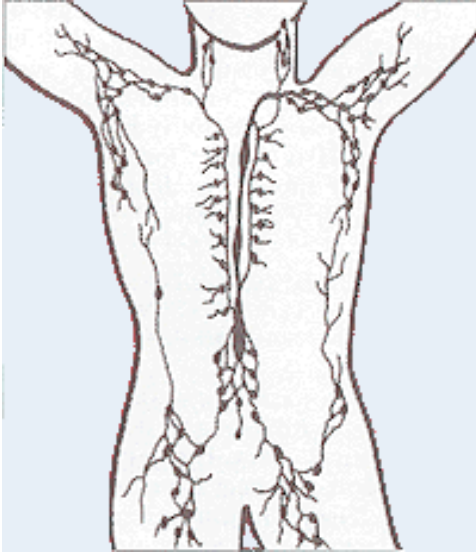

---

---

---

---

---

---

---

---

---

---

---

---

---

---

---

---

---

---

---

---

---

---

---

---

---

---

---

---

---

---

---

---





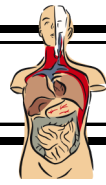

Afferent lymphatic vessel



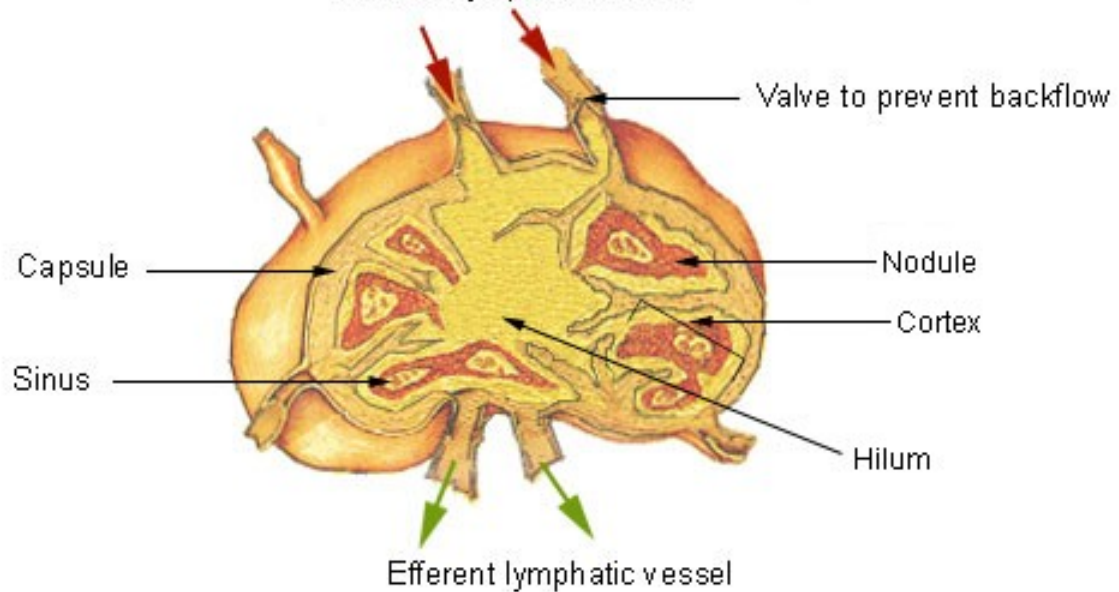

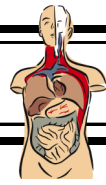

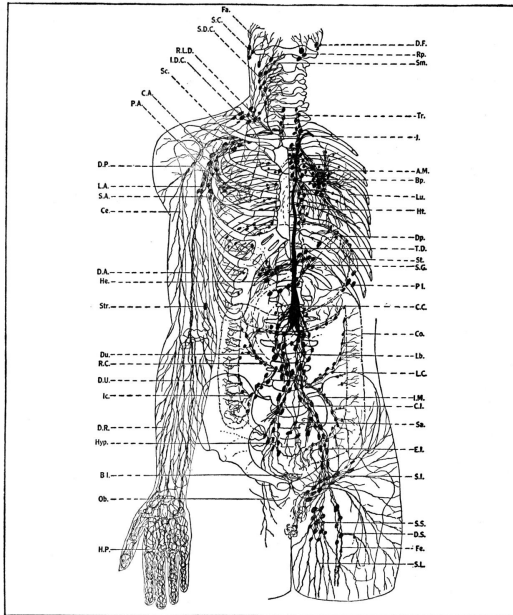

[illegible]This image shows a single sheet of white paper with horizontal ruling lines. The lines are evenly spaced and extend across the width of the page. There are no margins, text, or other markings on the paper.



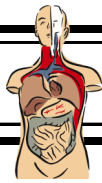

# ANATOMY



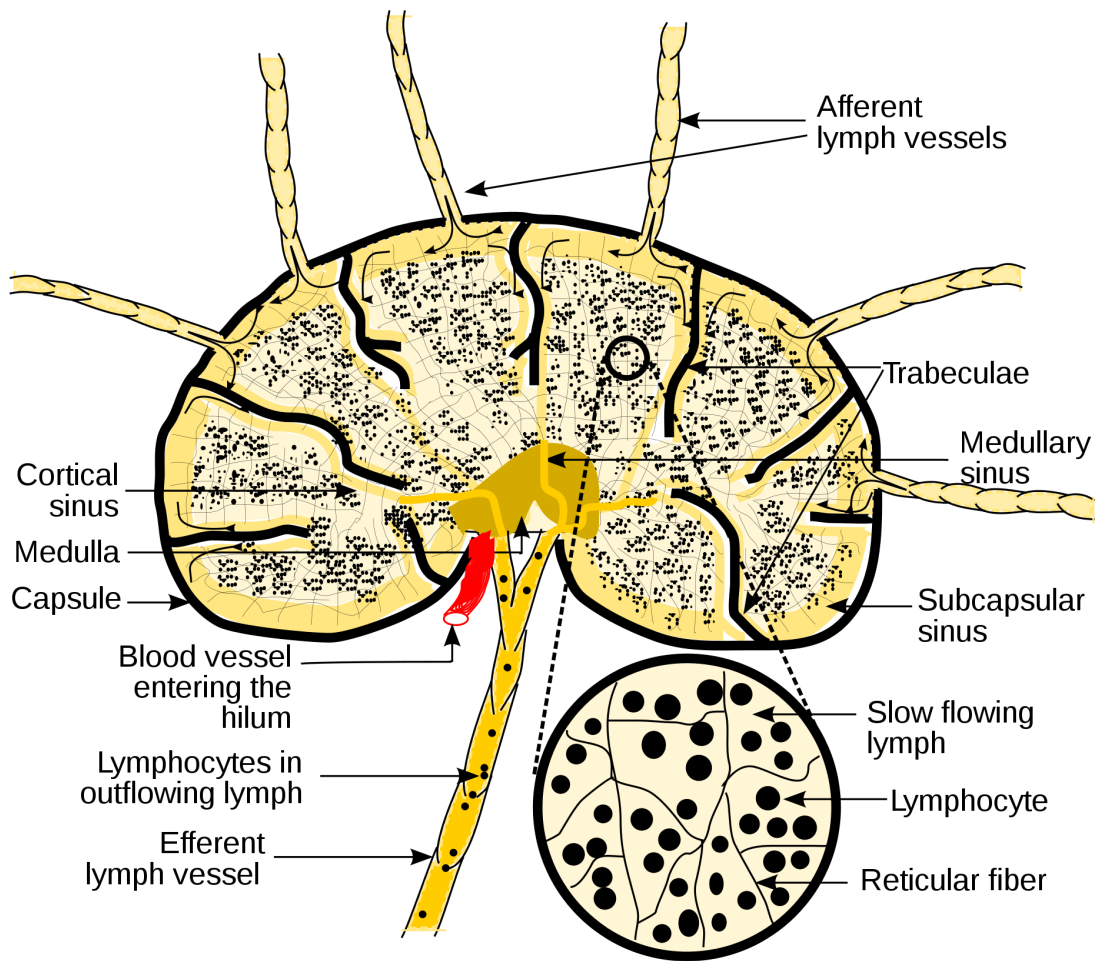

---

---

---

---

---

---

---

---



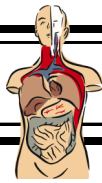

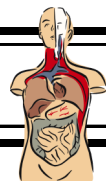

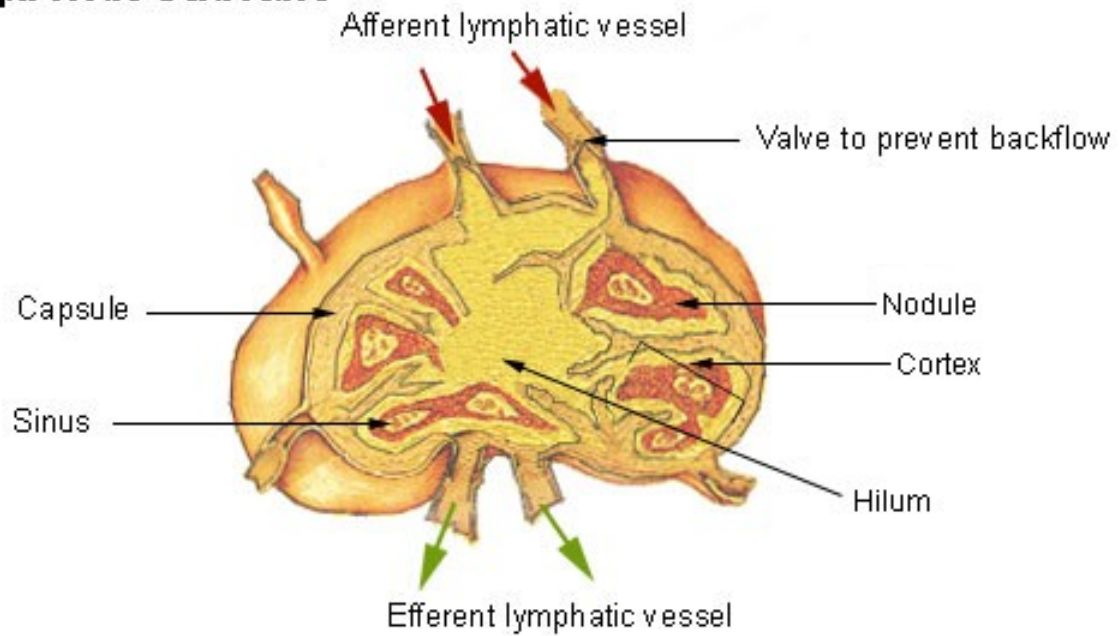

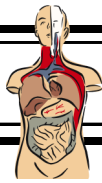

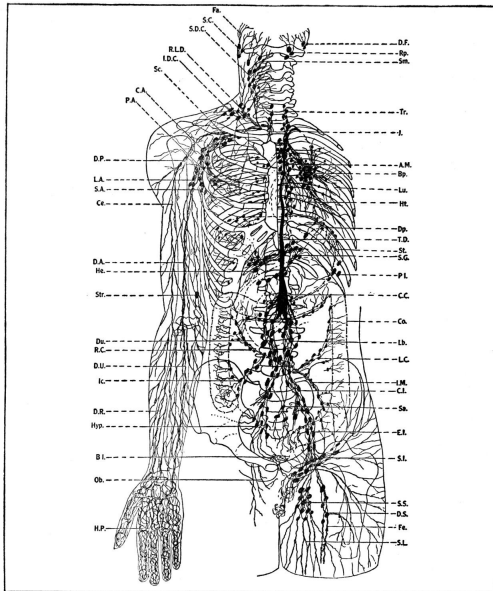

A series of horizontal lines for handwriting practice. Each set consists of a solid top line, a dashed midline, and a solid bottom line. There are three such sets stacked vertically.[illegible]



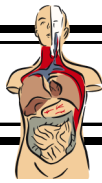

# ANATOMY



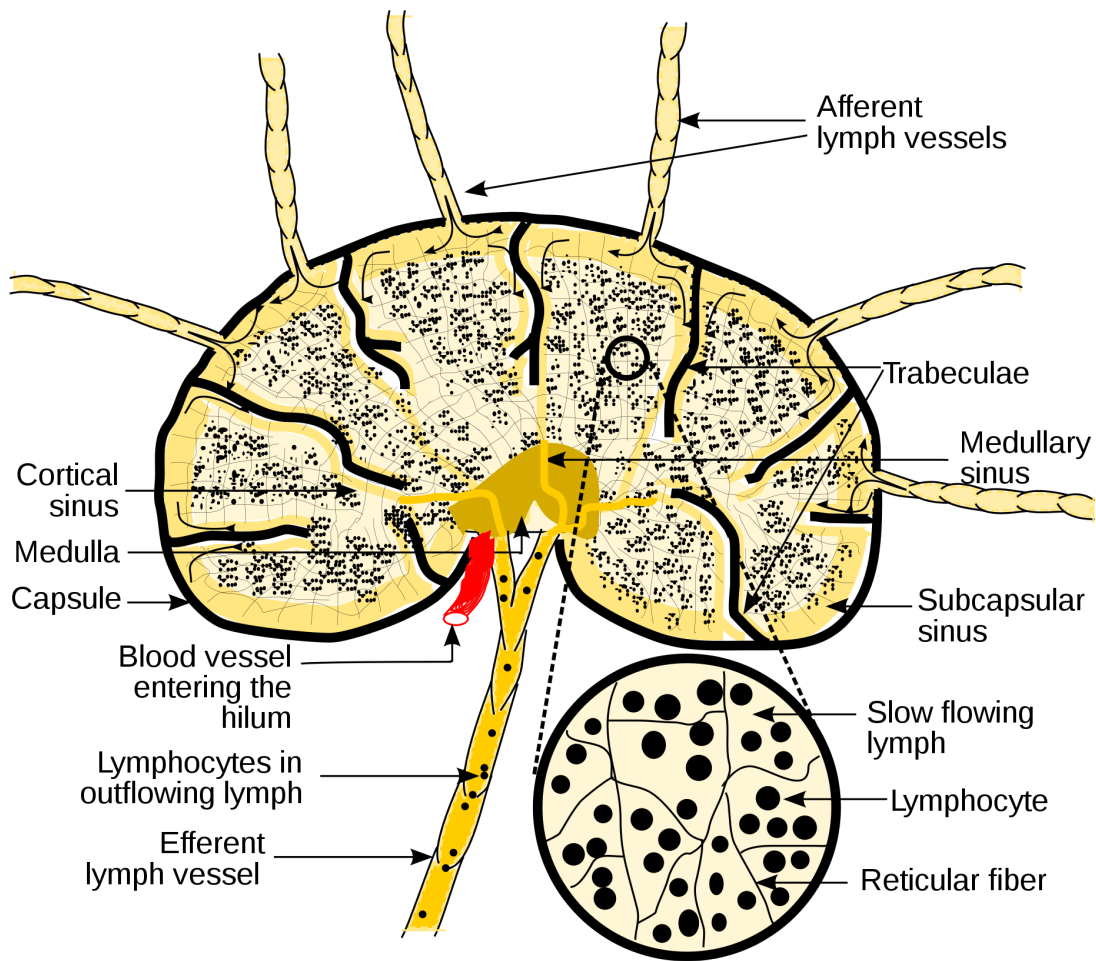

---

---

---

---

---

---

---

---

---

---

