MUSCULAR SYSTEM



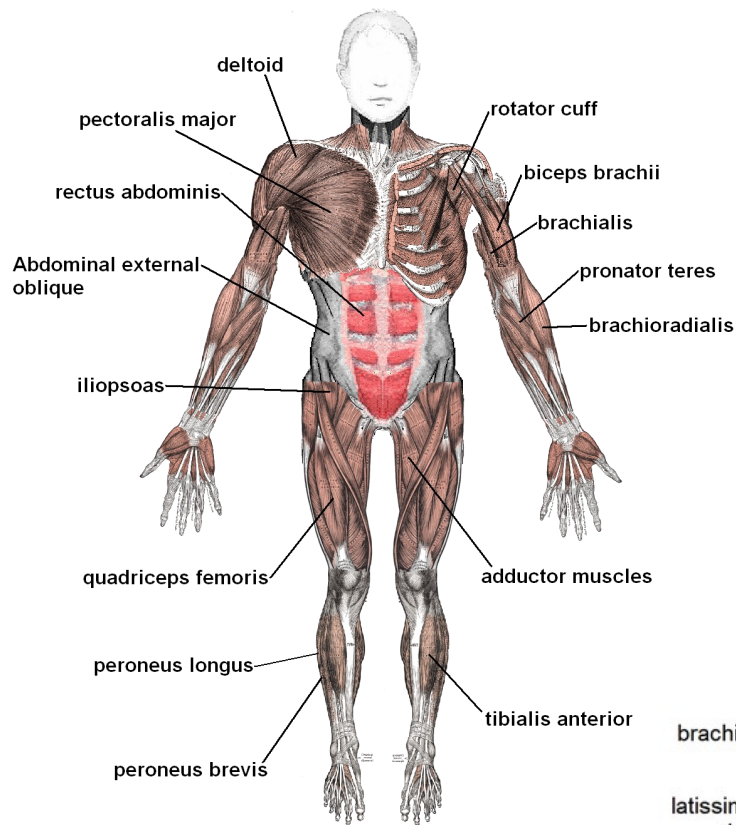

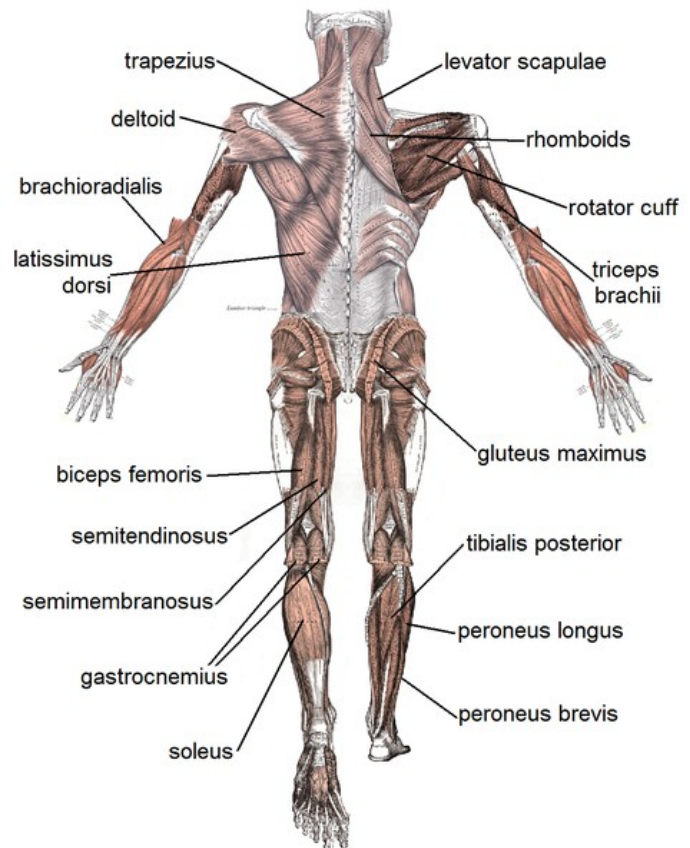

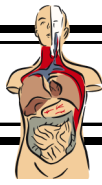

MUSCULAR SYSTEM



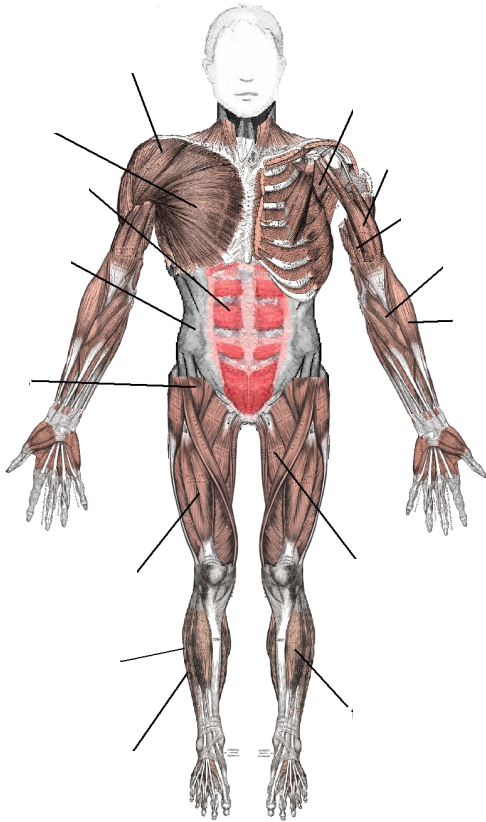

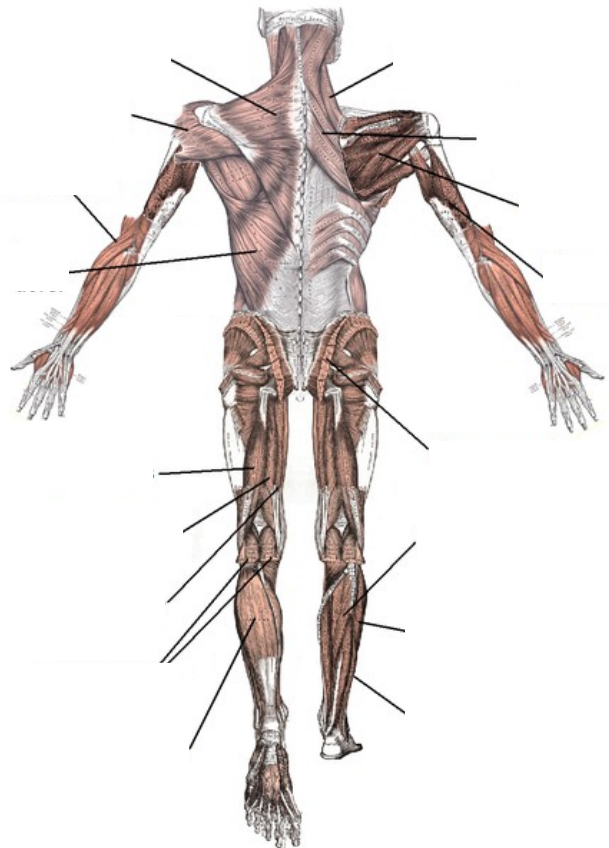

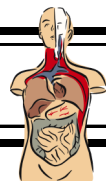

MUSCULAR SYSTEM



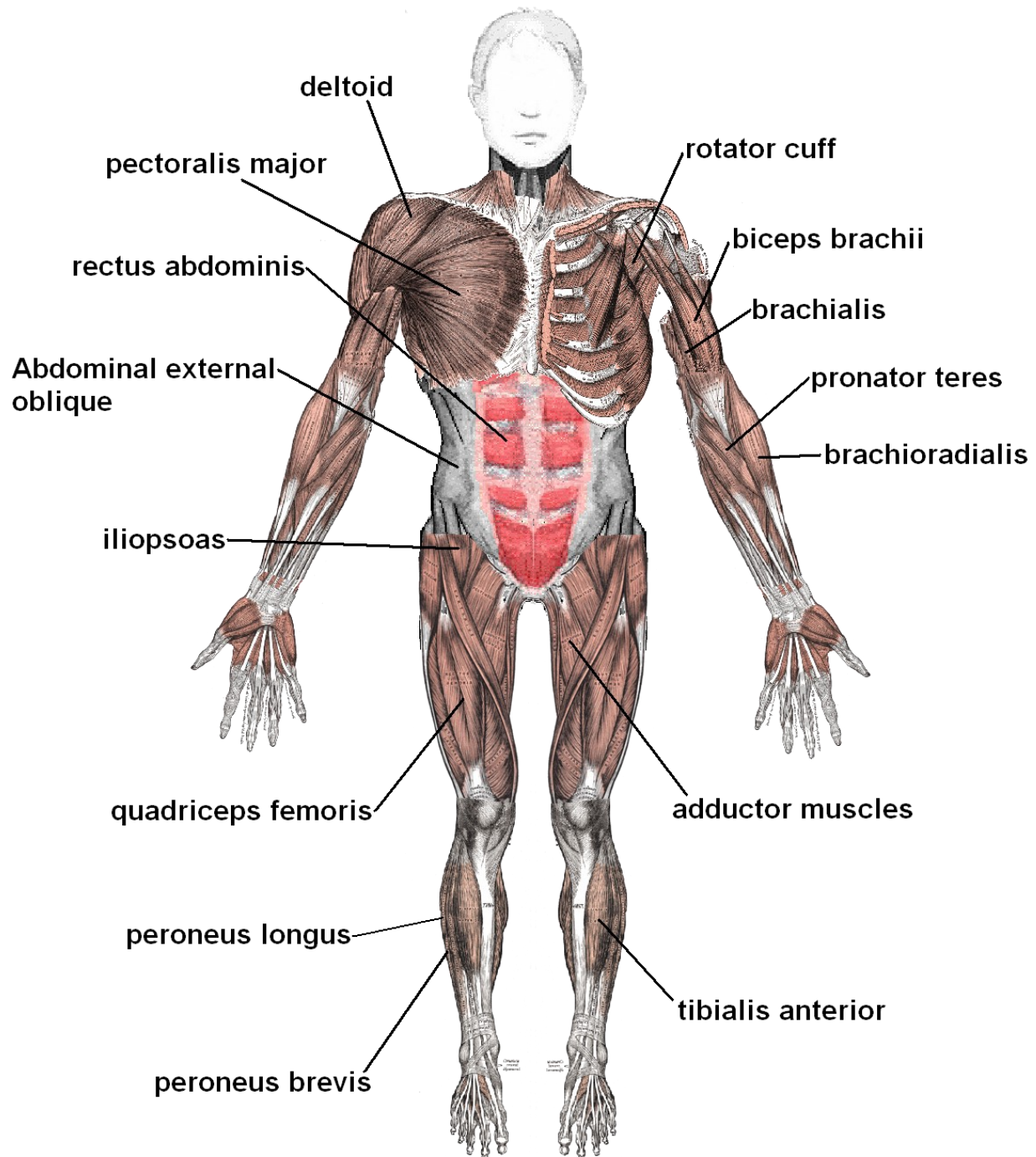

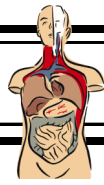

MUSCULAR SYSTEM



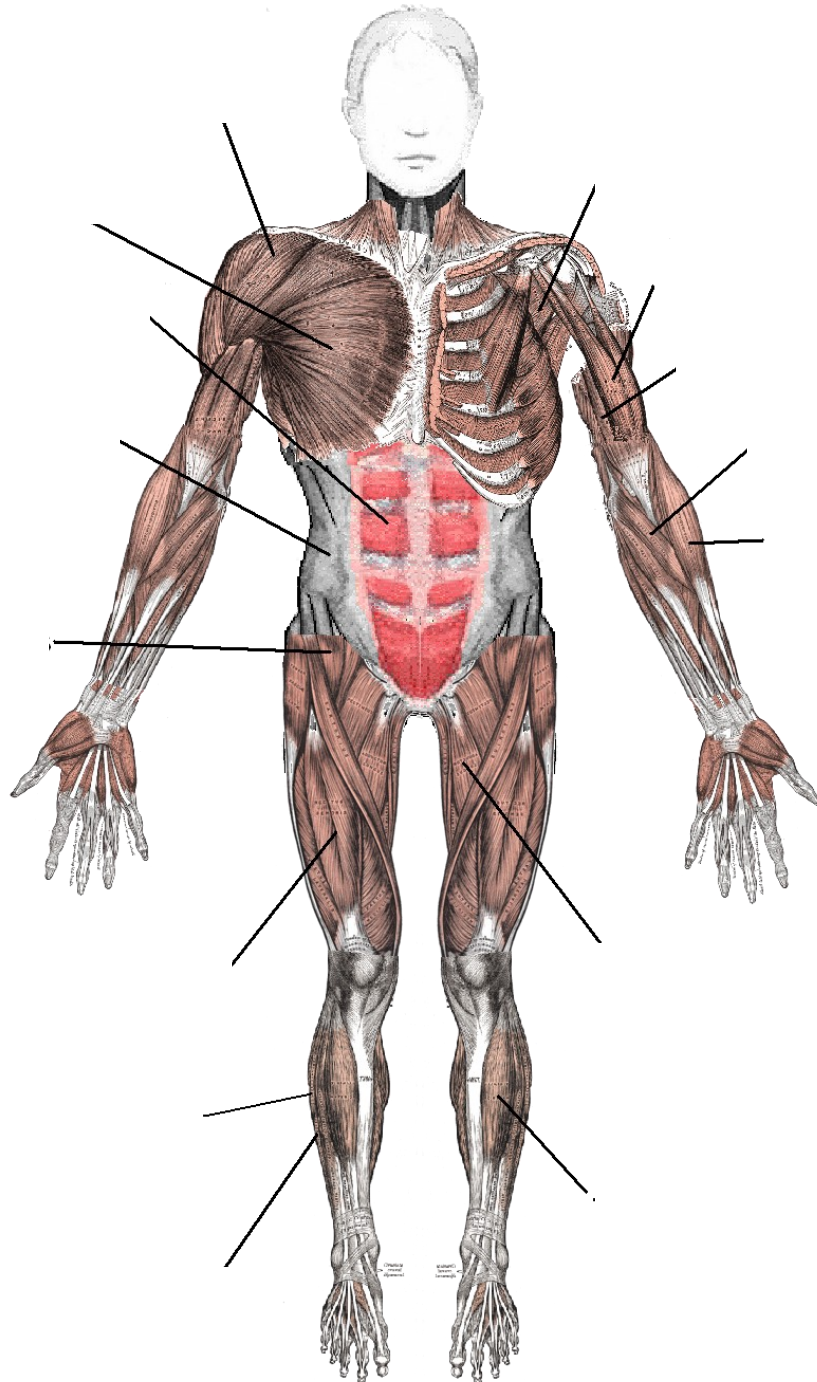



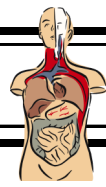

MUSCULAR SYSTEM



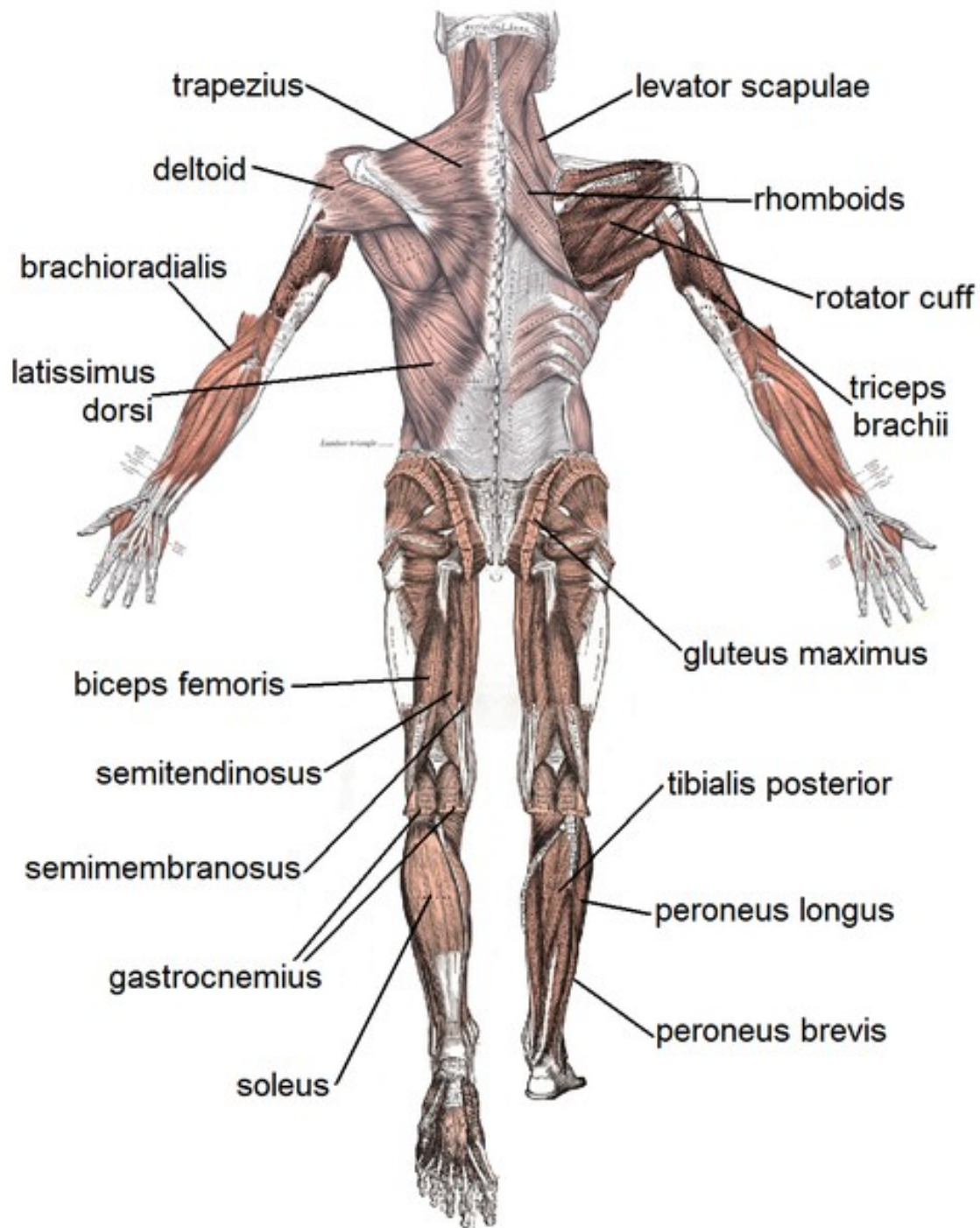



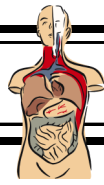

MUSCULAR SYSTEM





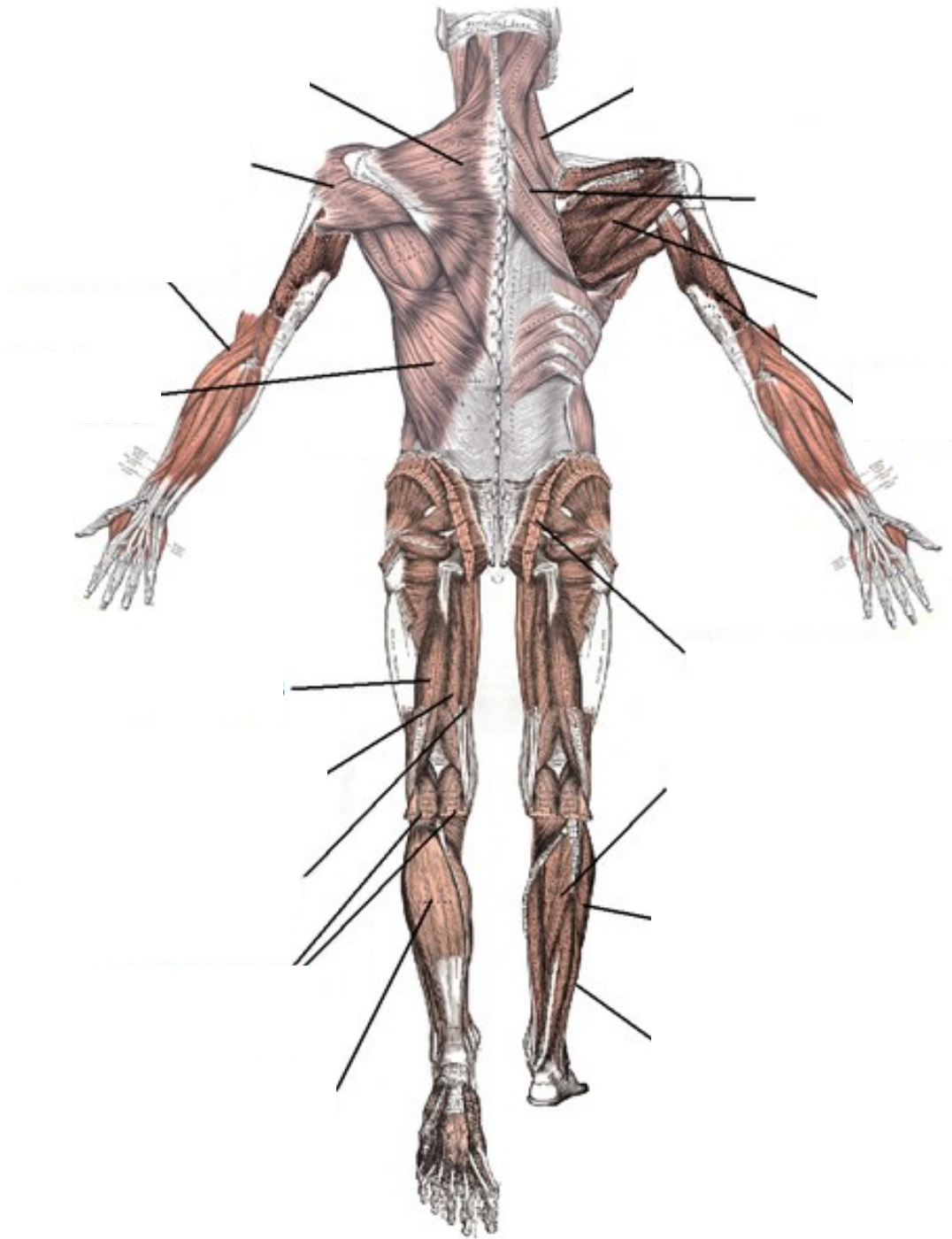

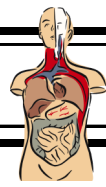

MUSCULAR SYSTEM



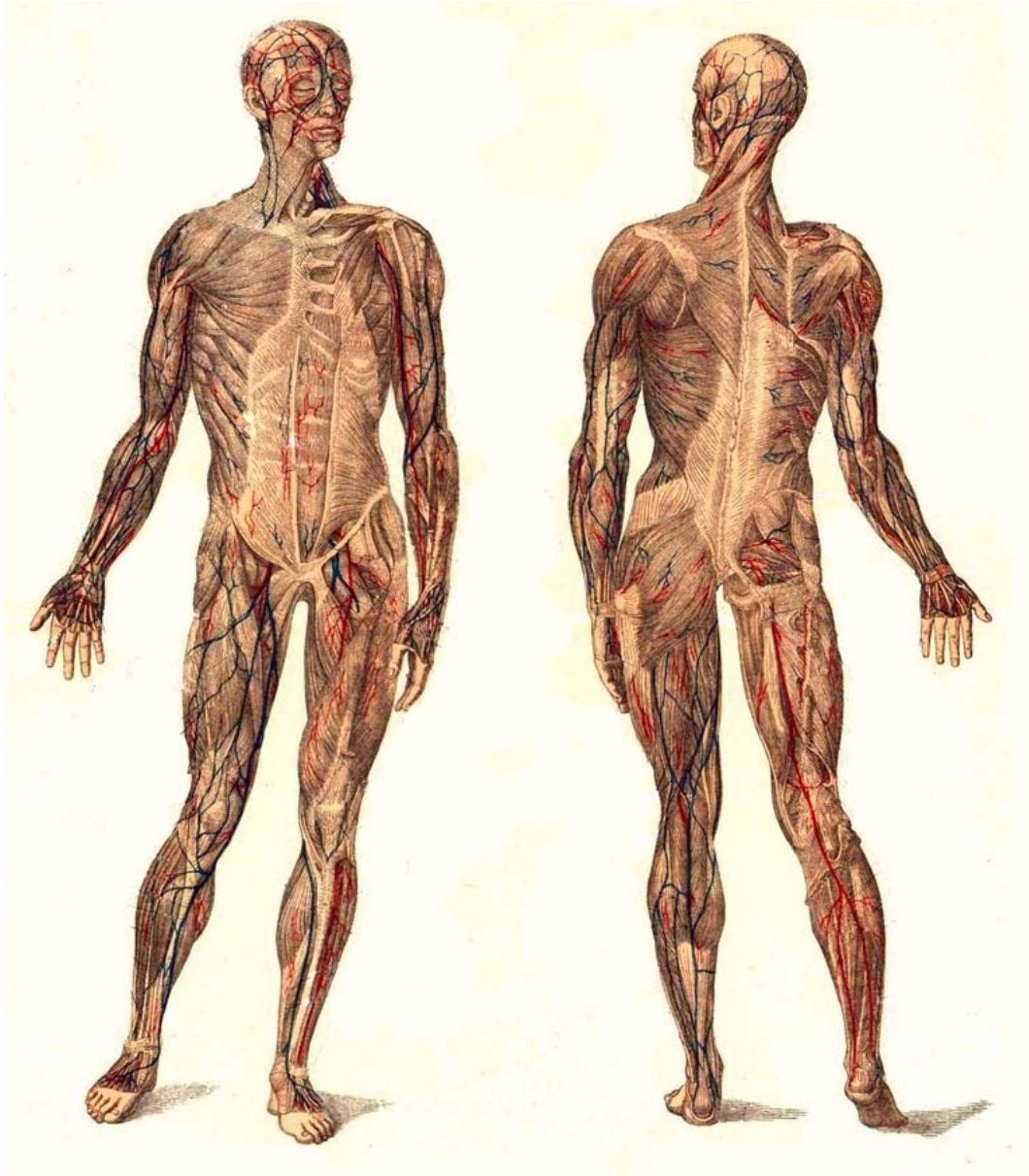

by:

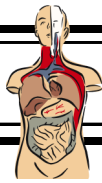

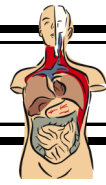



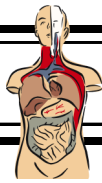

ANATOMY



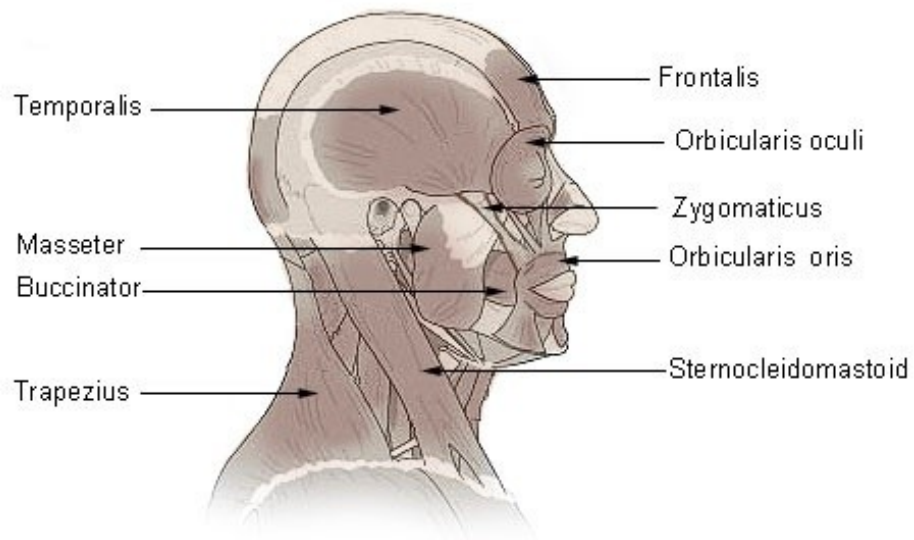

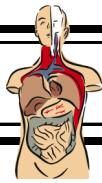

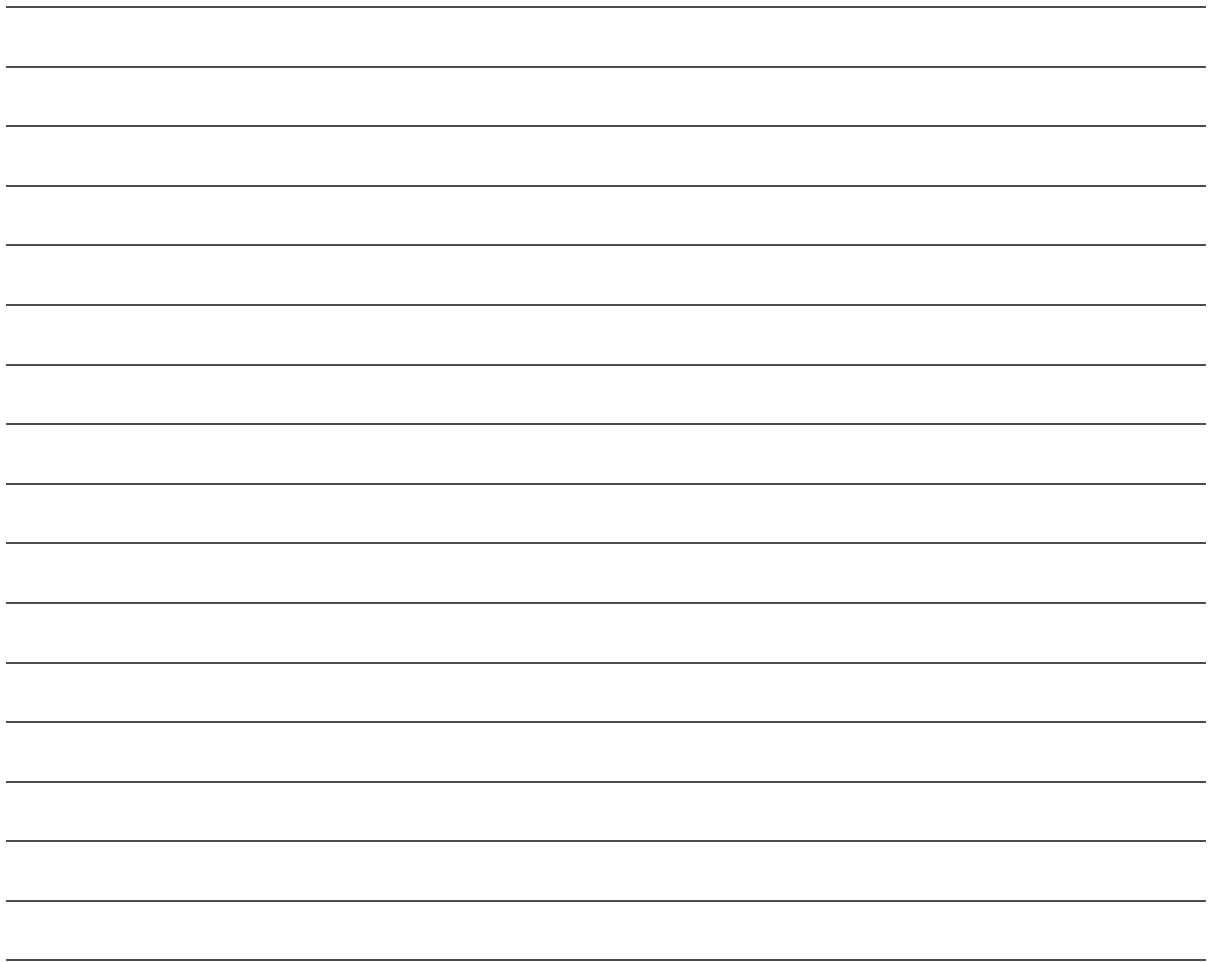

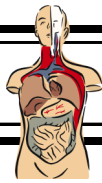



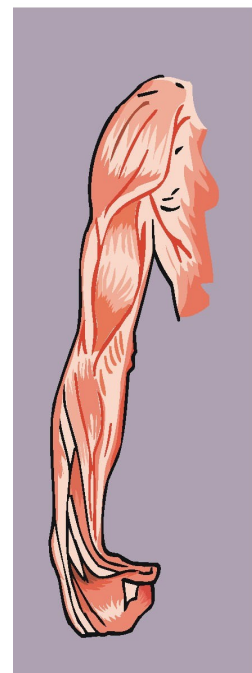



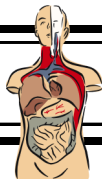

ANATOMY



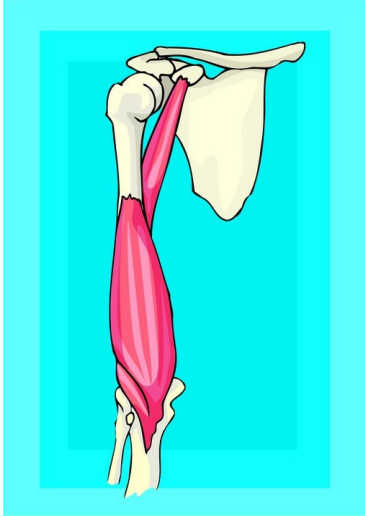

**b
i
c
e
p**

**t
r
i
c
e
p**

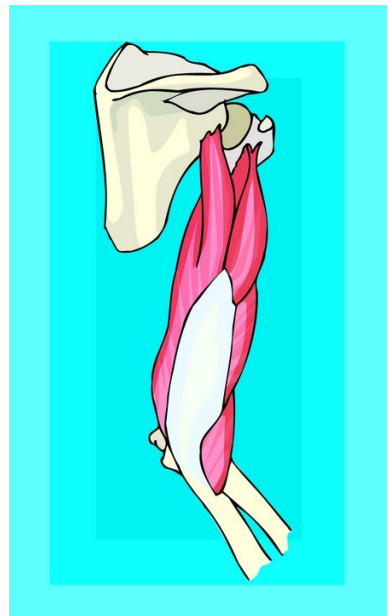



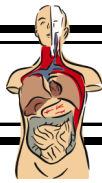

ANATOMY



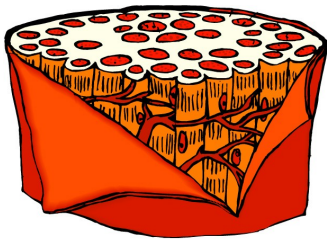

Cross section Muscle



Skeletal muscle



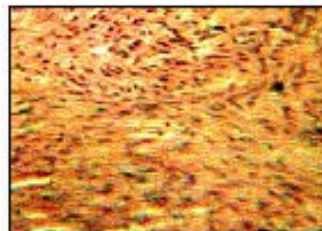

Smooth muscle



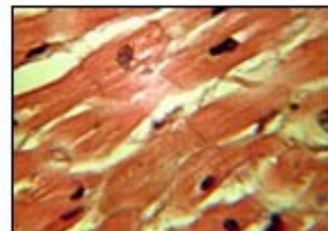

Cardiac muscle

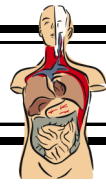

ANATOMY



Muscles of the Trunk









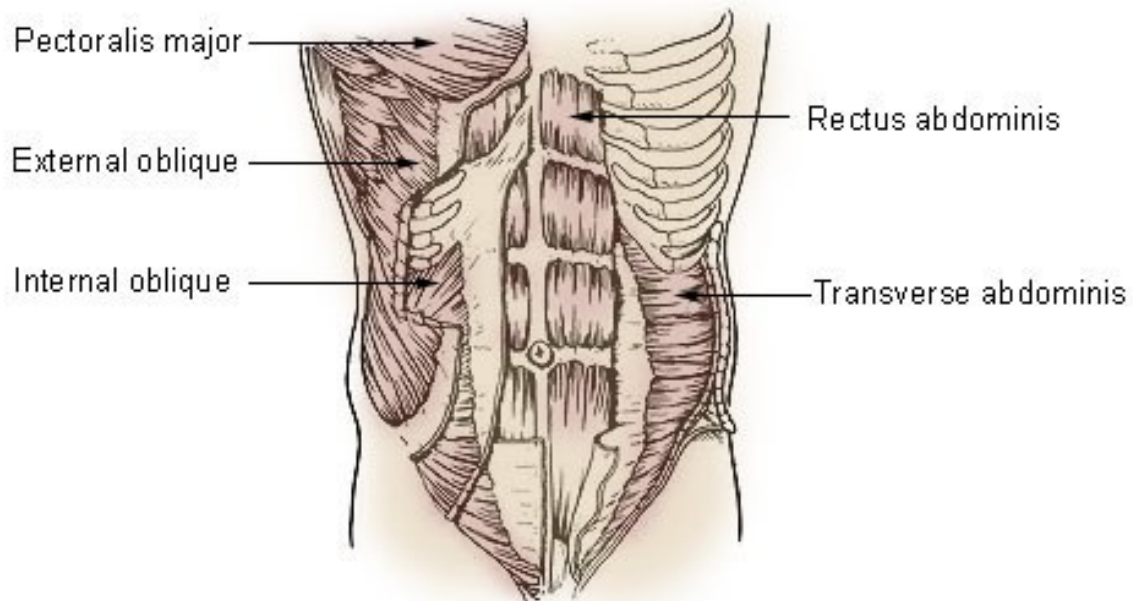



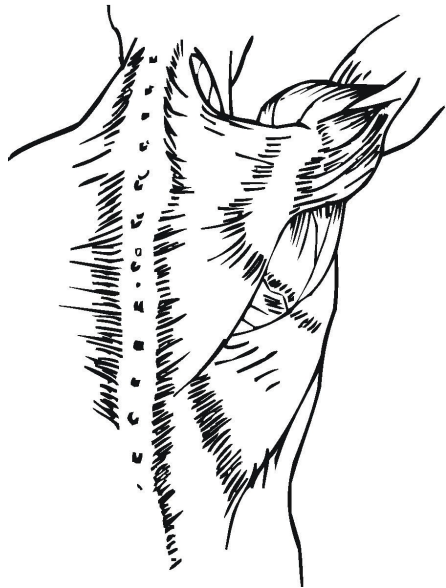

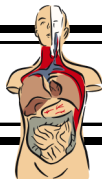

ANATOMY



Anterior Deltoid



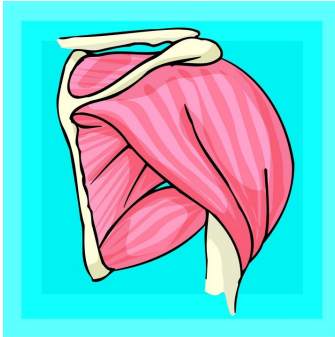

Pectoralis Minor

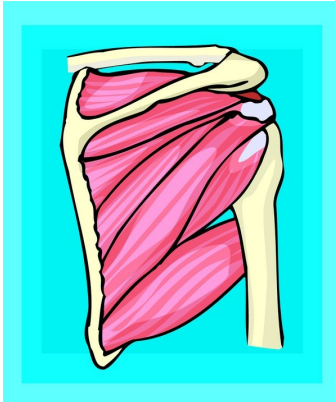

Pectoralis Major











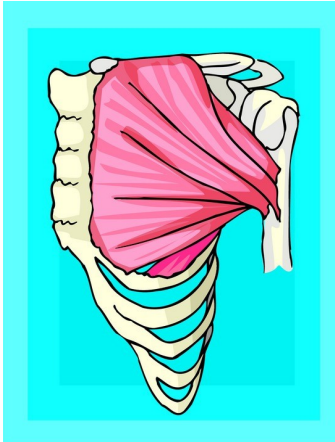



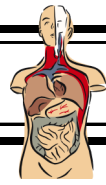

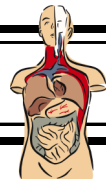





ANATOMY





Blank writing lines for notes.

Blank writing lines for notes.



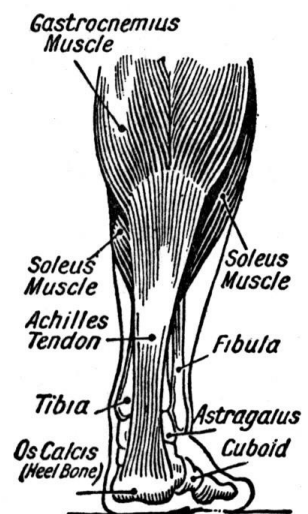





ANATOMY





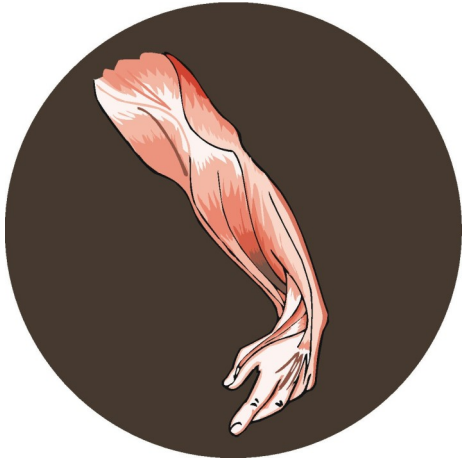

Handwriting practice lines consisting of solid top and bottom lines with a dashed middle line.

Handwriting practice lines consisting of solid top and bottom lines with a dashed middle line.





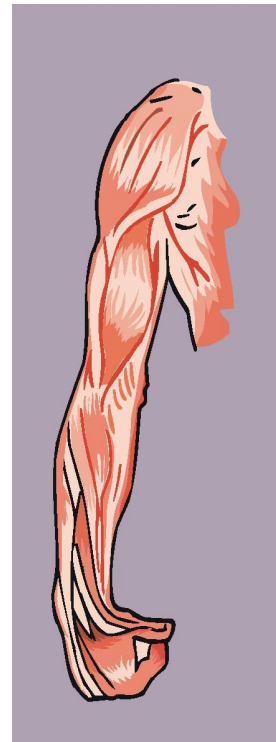





ANATOMY





**b
i
c
e
p**

Handwriting practice lines for the word 'bicep'.

Blank handwriting practice lines.

Blank handwriting practice lines.

**t
r
i
c
e
p**

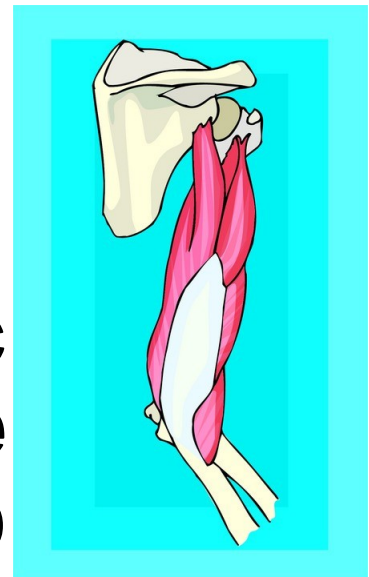







ANATOMY



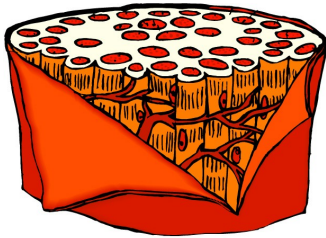

Cross section Muscle



Skeletal muscle



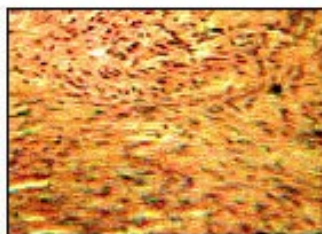

Smooth muscle



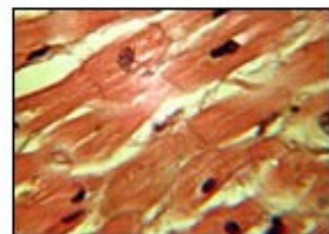

Cardiac muscle







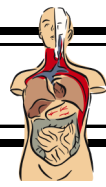





ANATOMY



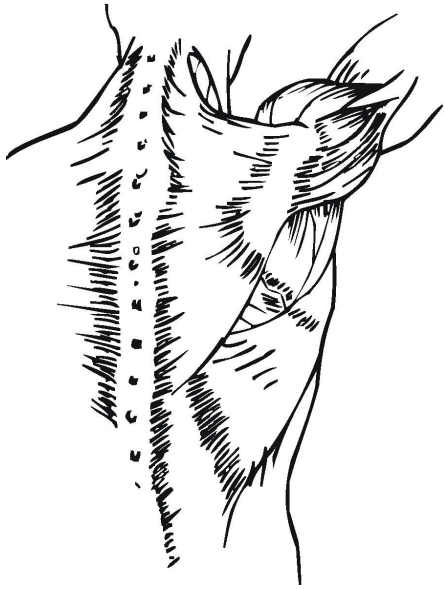

Handwriting practice lines consisting of solid top and bottom lines with a dashed middle line.

Handwriting practice lines consisting of solid top and bottom lines with a dashed middle line.



