NERVOUS SYSTEM



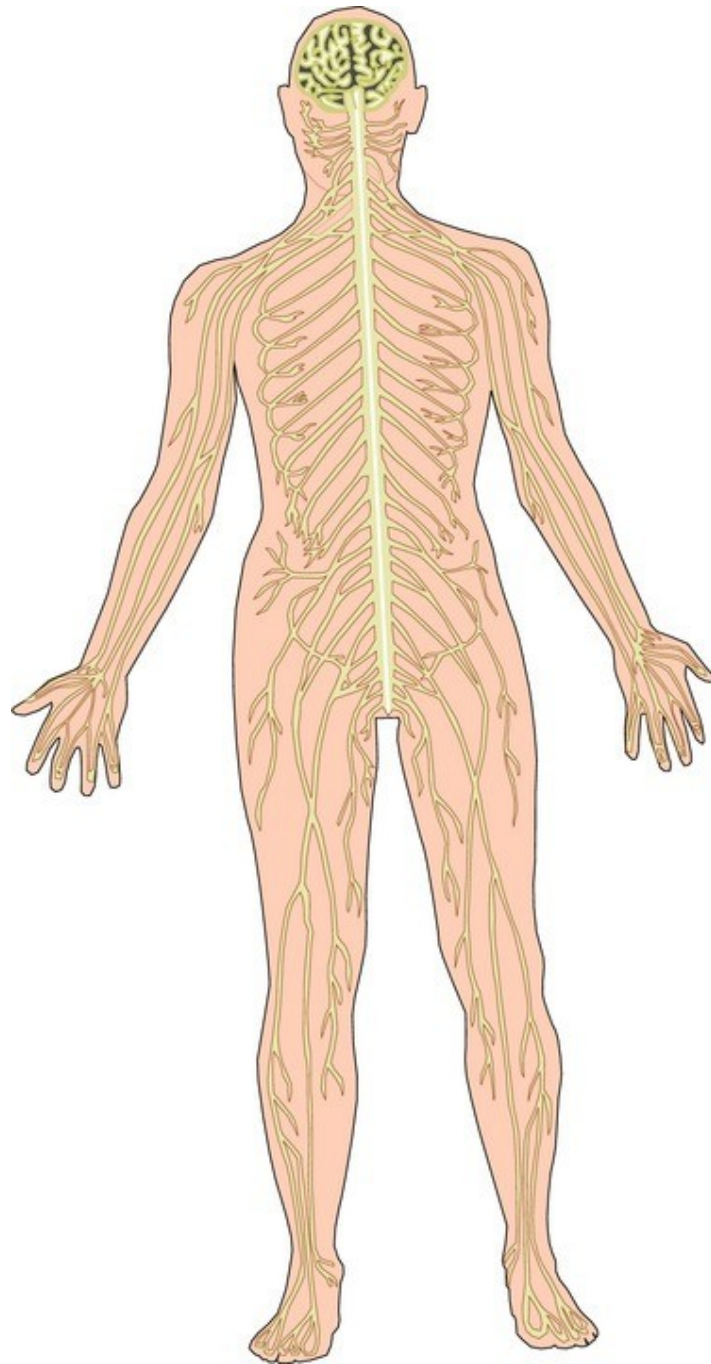

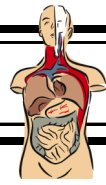

NERVOUS SYSTEM



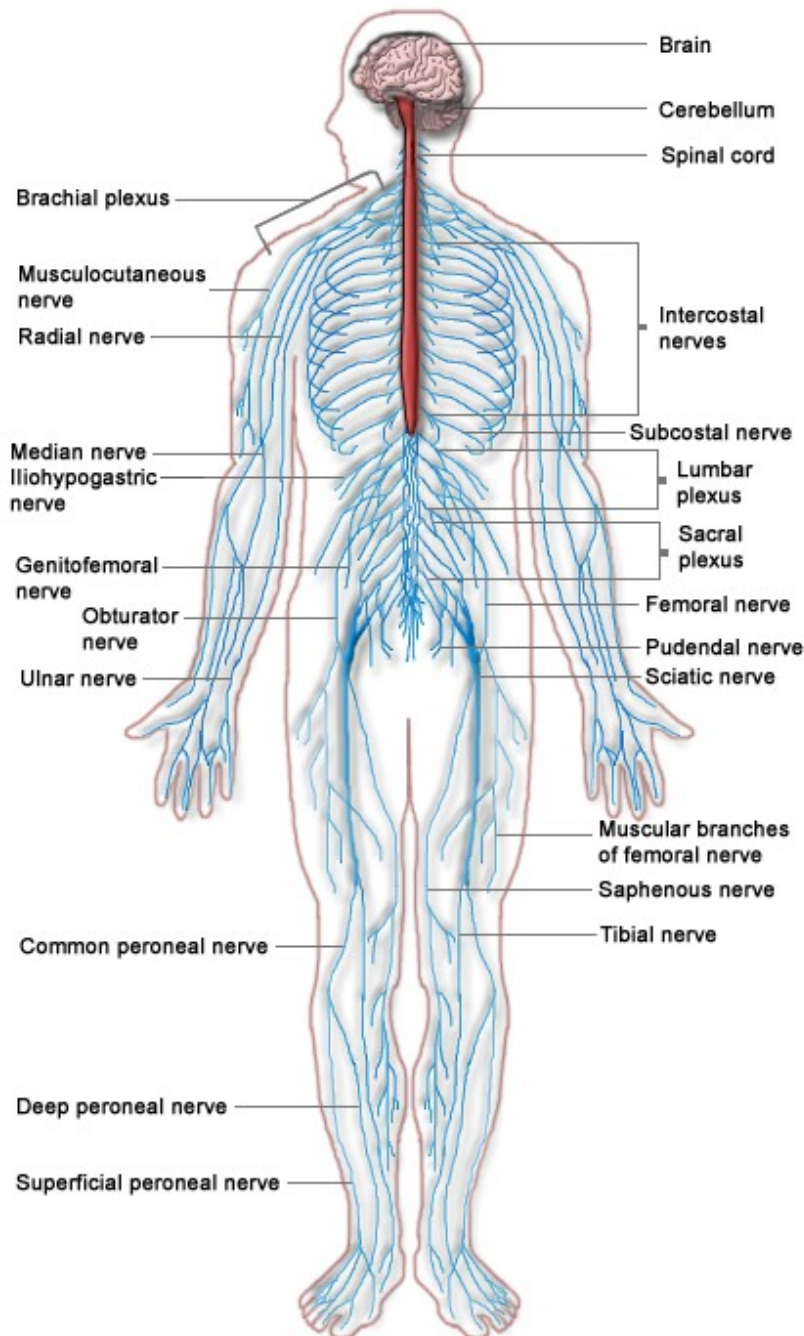

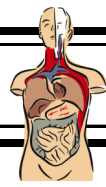

NERVOUS SYSTEM



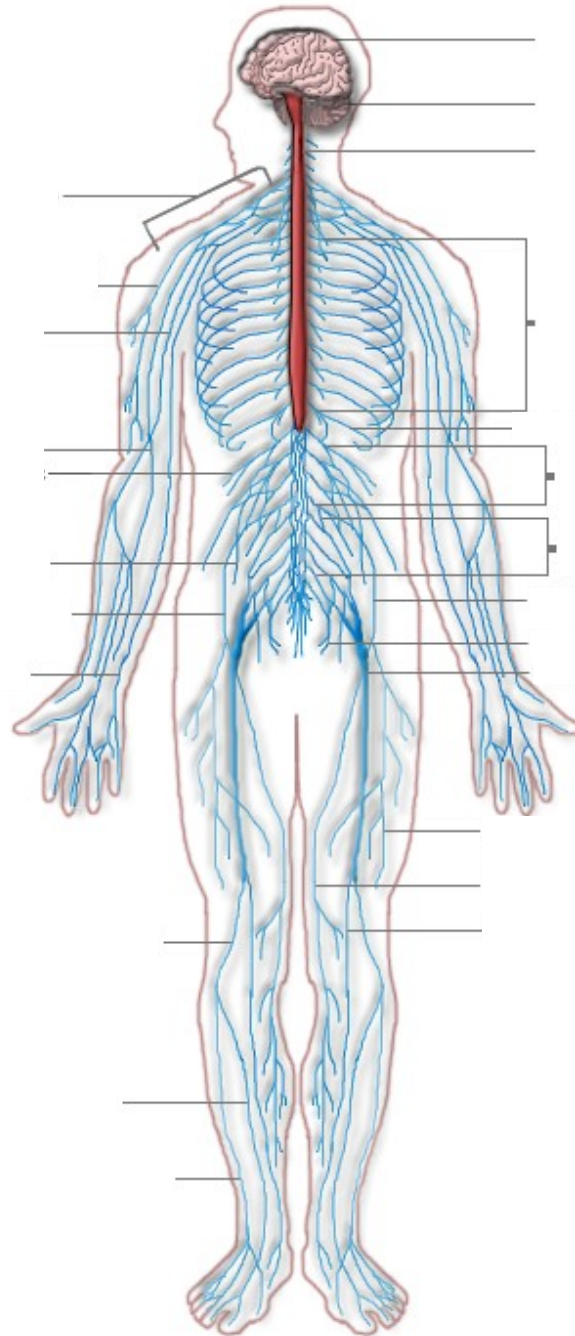

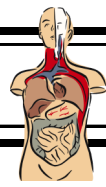

NERVOUS SYSTEM



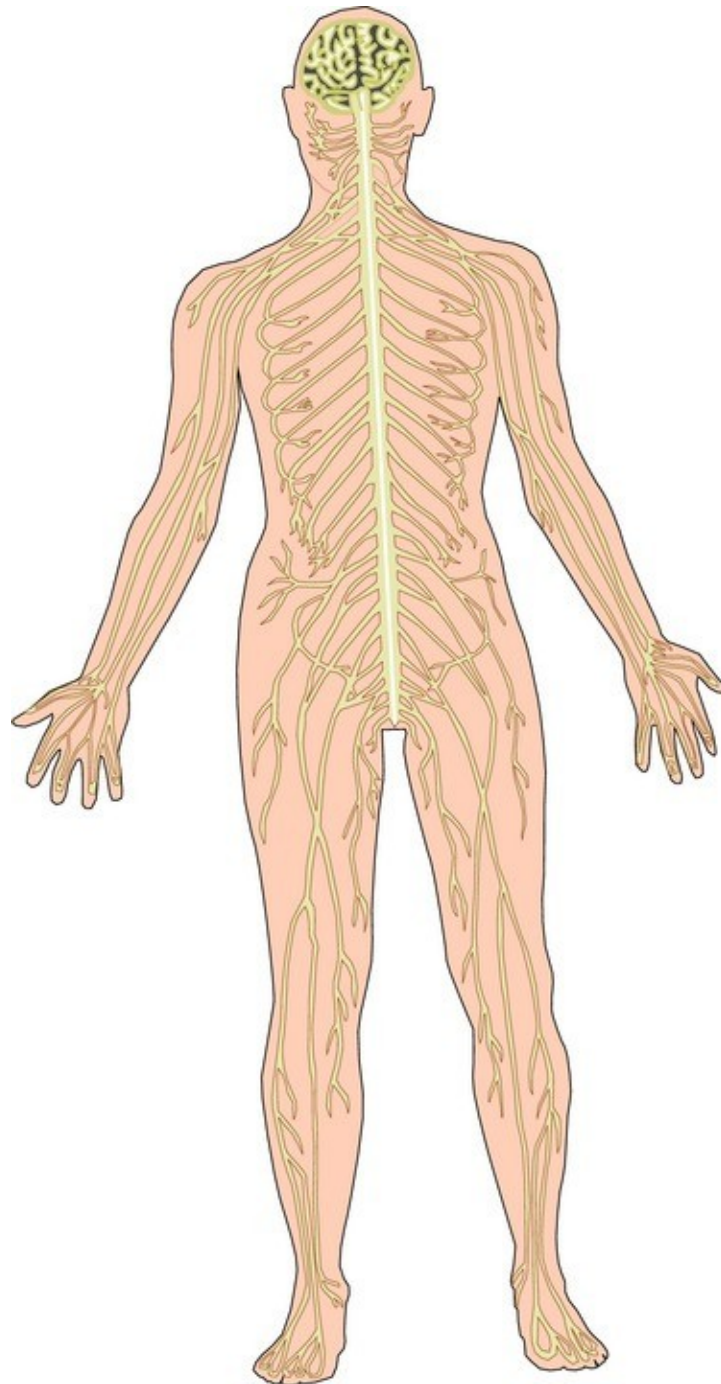

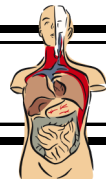

NERVOUS SYSTEM



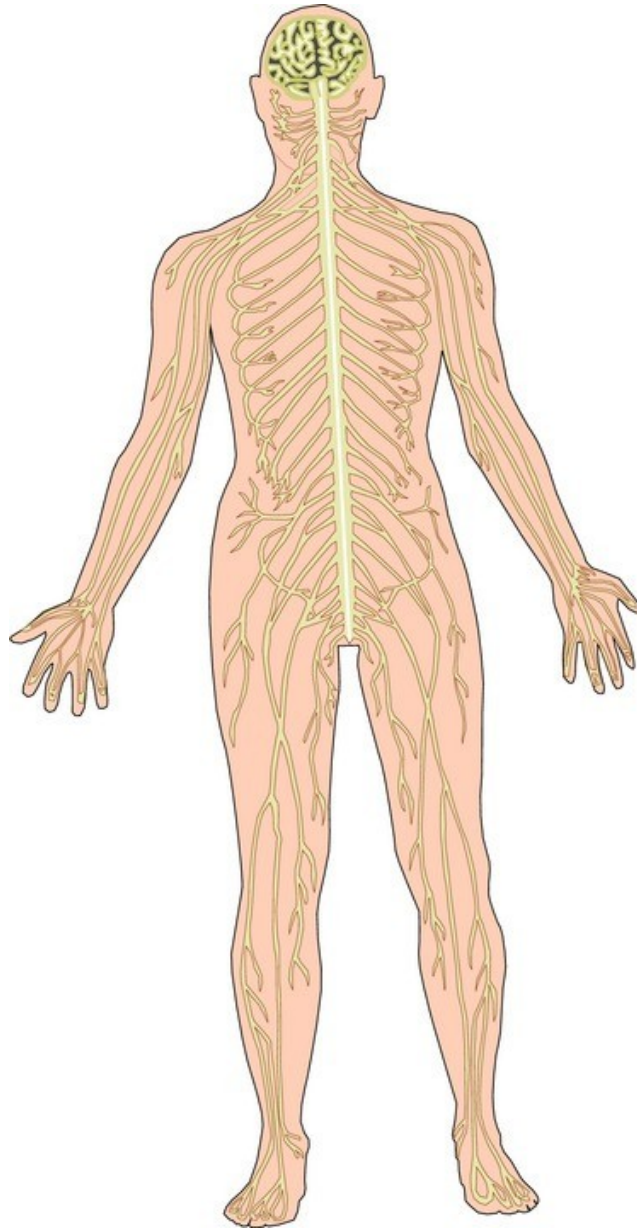

by:





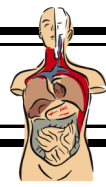

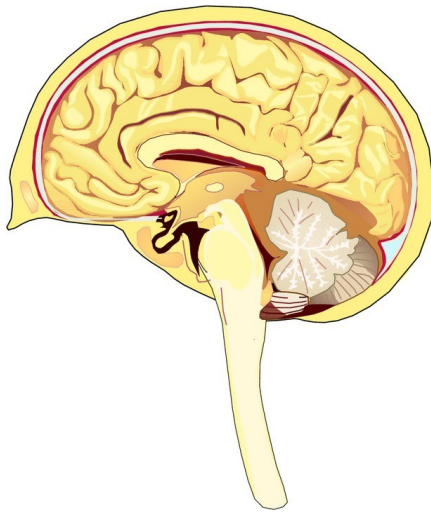

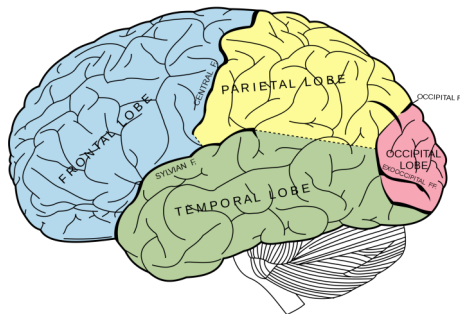

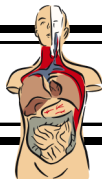

The Nerve Cell

[illegible]



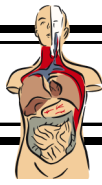

ANATOMY



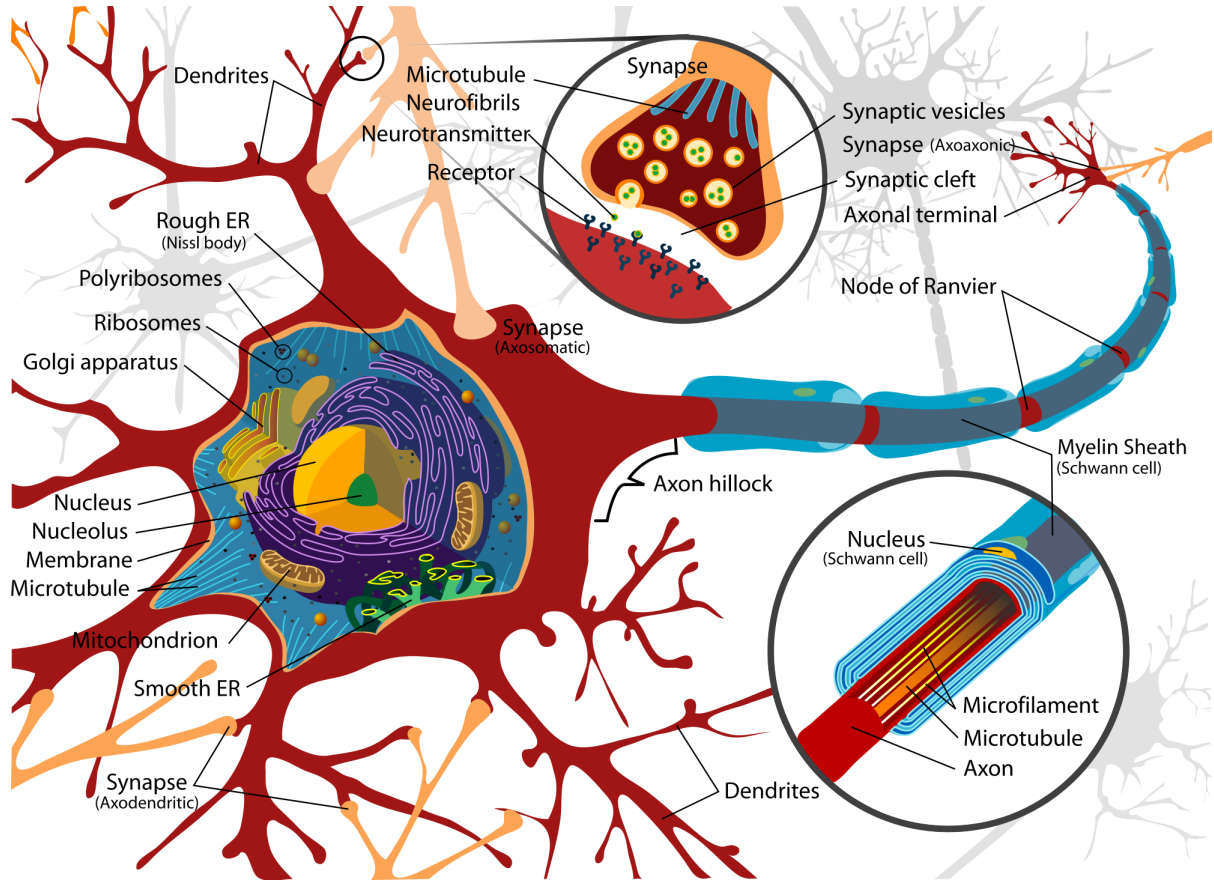

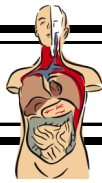

ANATOMY



Vertebral Column

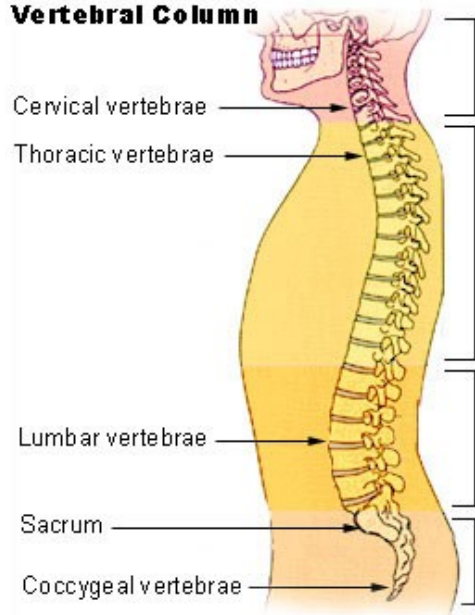

Cervical curve

Thoracic curve

Lumbar curve

Sacral curve





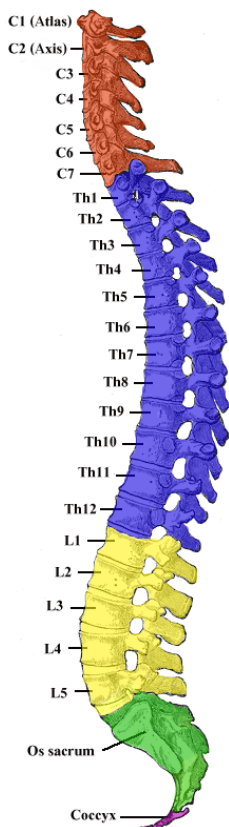

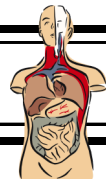

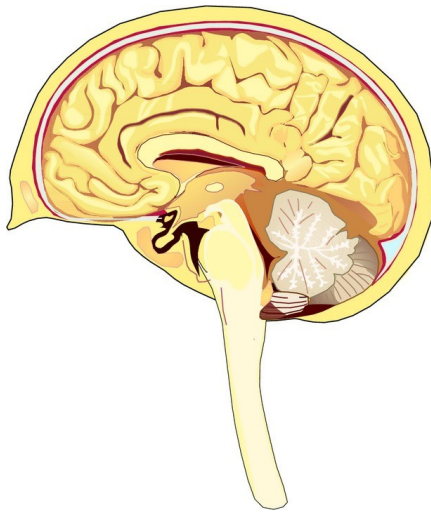

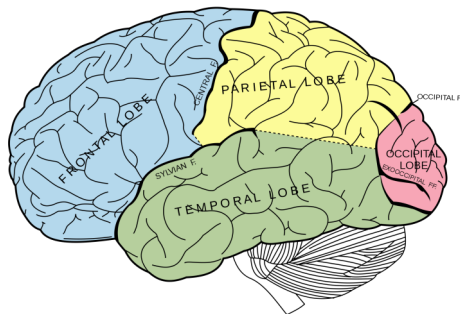

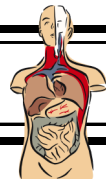

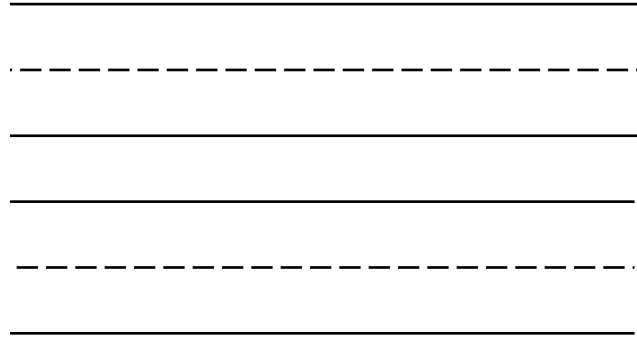

This image shows a blank sheet of handwriting practice paper. It features four identical sets of horizontal guidelines arranged vertically. Each set includes three lines: a solid top line, a dashed middle line, and a solid bottom line, providing a structured space for practicing letter formation and alignment.





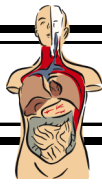

ANATOMY



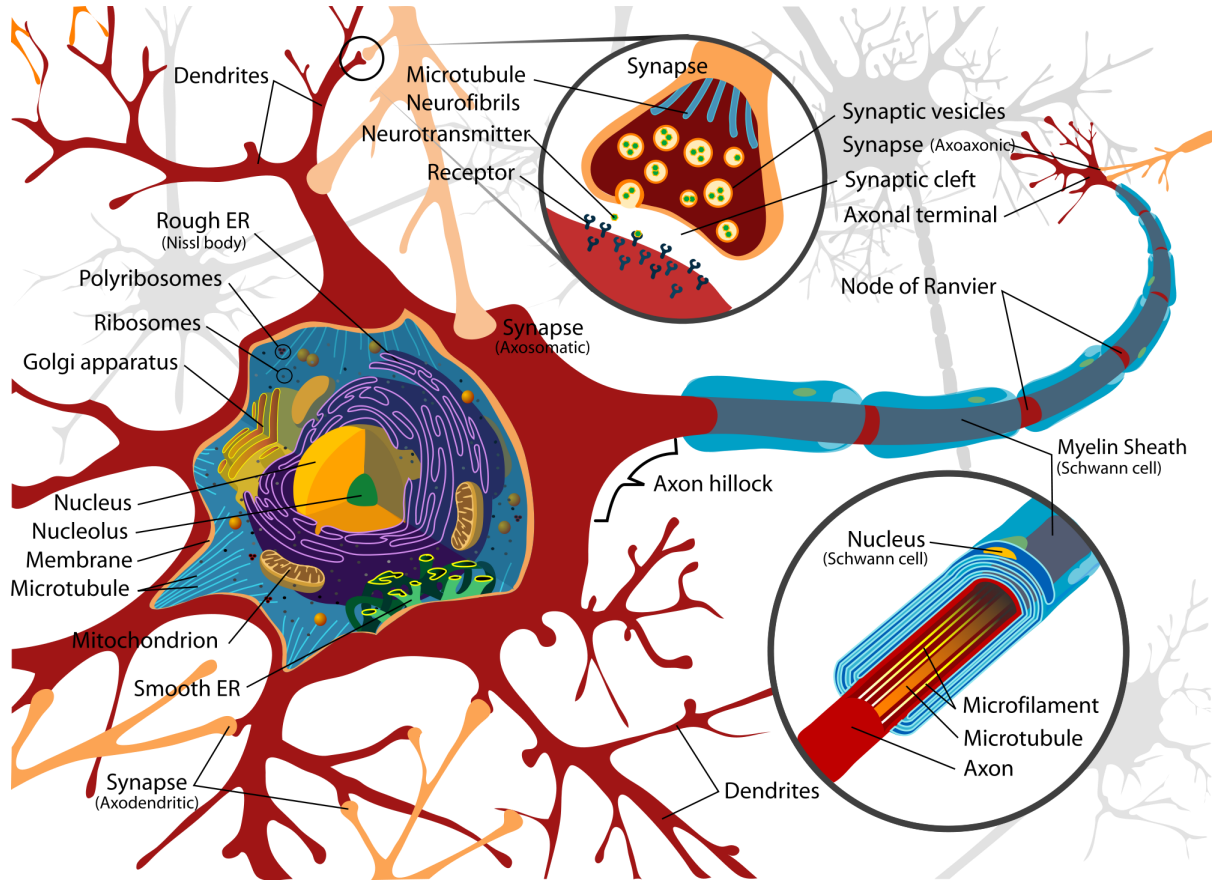

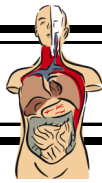

ANATOMY



Vertebral Column



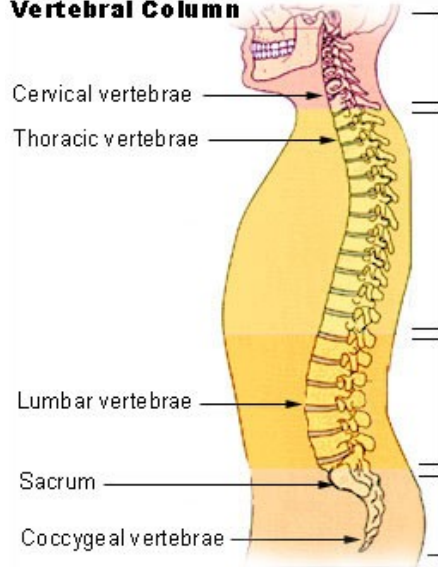

Cervical curve

Thoracic curve

Lumbar curve

Sacral curve

